



Patient Name : **MR. TARIQ AL FAYAD M**

Age : 22 years (Male)

Referral : Dr. SHAUN(Shankara eye hospital)

Reg. ID : D - 441

Report Date : Sep 17, 2019, 04:25 p.m.

Sample Date : Sep 16, 2019, 07:42 p.m.

Sample ID : 192590004

Test Description	CBC	
	Value(s)	Reference Range
CBC		
RBC COUNT	2.4 million/cumm	4.5 - 5.5
HEMOGLOBIN	6.3 gm/dL	13.0 - 17.0
PCV/HCT	22.8 %	40 - 50
MCV	94.2 fL	83 - 101
MCH	26.0 pg	27 - 32
MCHC	27.6 fL	31.5 - 34.5
RDW	22.2 %	11.6 - 14.6
TOTAL WBC COUNT	4120 cells/cumm	4000 - 10000
DIFFERENTIAL COUNT		
NEUTROPHILS	47.1 %	40 - 80
LYMPHOCYTES	44.4 %	30 - 50
EOSINOPHILS	1.5 %	1 - 6
MONOCYTES	6.8 %	2 - 10
BASOPHILS	0.2 %	0 - 2
PLATELET COUNT	90000 cells/cumm	150,000 - 410,000

****END OF REPORT****

Dr. Hema Vaneeswari. C., MD
CONSULTANT PATHOLOGIST



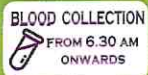

T. Nagar

: MNRI-Proscans, 90/40A, 1st, Main Road, CIT Nagar, Nandanam, Chennai-35. ☎: 044 - 2434 4892 / 91-90030 03722

Villivakkam

: # 36 & 39, MTH Road, Villivakkam, Chennai - 49. (Near Nadhamuni Theatre) ☎: 044-4333 5557 / 4558 5557 / 91-89398 3332

Madipakkam

: New No.63, Medavakkam Main Road, Ullagaram. (Opp. Kumaran Theatre), Ch.-91. ☎: 044 - 4213 3877 / 91-96770 61155

Iyyapanthangal

: # 1/64, Mount Poonamallee High Road, Chennai - 56. ☎: 044-4863 8989 / 91-95660 50888

Poonamallee

: #9, Palankottai Street, Poonamallee, Chennai - 56. ☎: 044-2649 3833 / 91-95001 55844

Ranipet

: Kellys Road, Ranipet, Tamilnadu - 623401. ☎: 91-90030 03736



Patient Name : **MR. TARIQ AL FAYAD M**
Referral : Dr. SHAUN(Shankara eye hospital)
Report Date : Sep 18, 2019, 11:31 a.m.
Sample Date : Sep 16, 2019, 07:42 p.m.

Age : 22 years (Male)
Reg. ID : D - 441
Sample ID : 192590004

PERIPHERAL SMEAR STUDY

Test Description	Value(s)	Reference Range
<u>PERIPHERAL SMEAR STUDY</u>		
RBC	Normocytic normochromic picture admixed with few microcytes and occasional macrocytes. Target cells seen. Few polychromatophilic cells seen. No parasites or inclusion bodies seen.	
WBC	Normal in count with a mild relative increase in percentage of lymphocytes. No immature cells seen.	
Platelets	In singles. Reduced. Occasional giant platelets seen.	
IMPRESSION	Normocytic normochromic anemia. Mild thrombocytopenia. Mild relative lymphocytosis.	

****END OF REPORT****

P. Preetha
Dr.P.Preetha D.C.P.,D.N.B(Path)
Consultant Pathologist